Ward's Bone Structure Model

470029-440



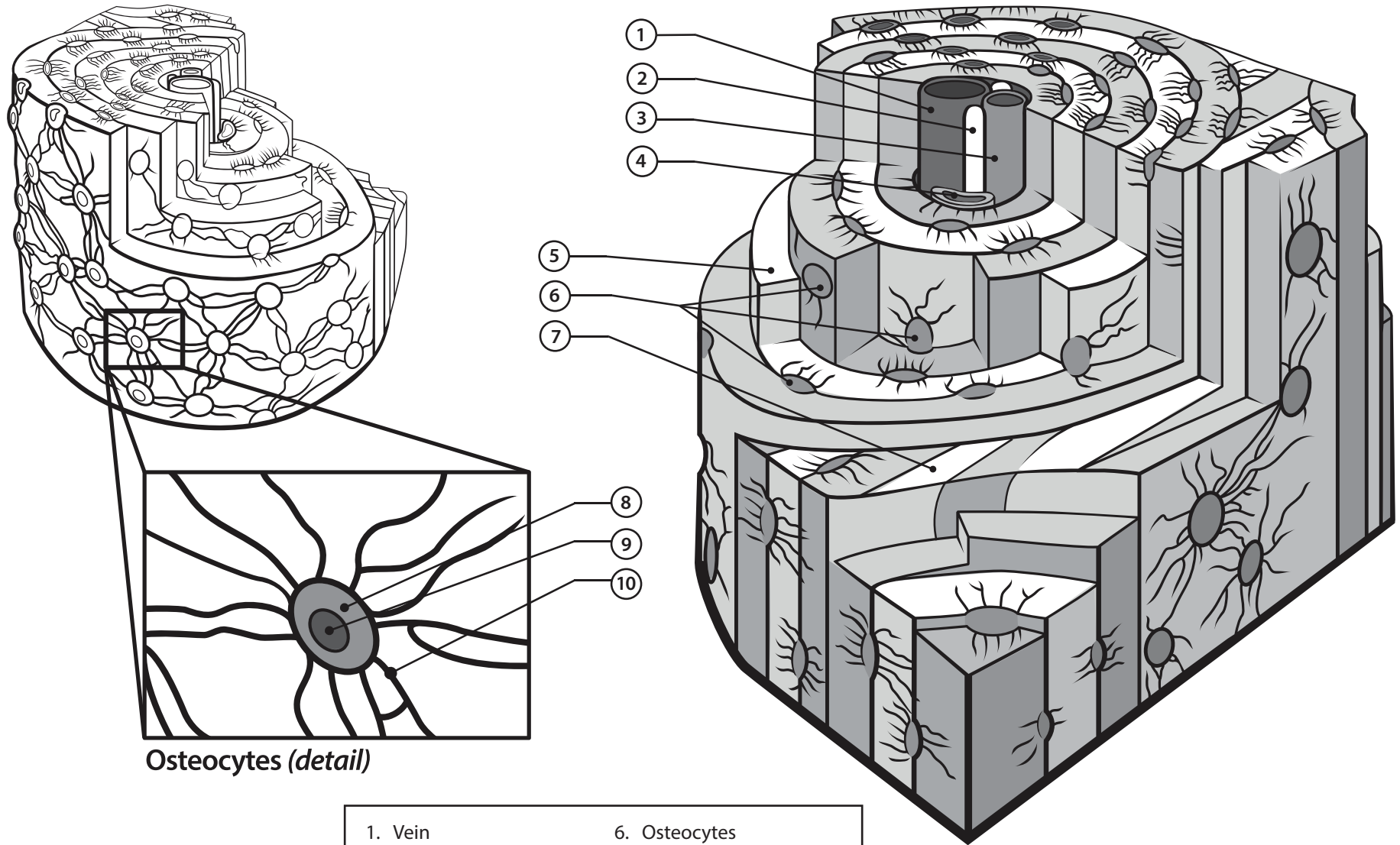

Osteocytes (detail)

- | | |
|------------------------|-----------------------------|
| 1. Vein | 6. Osteocytes |
| 2. Nerve | 7. Inter-haversian lamellae |
| 3. Artery | 8. Cell body |
| 4. Lymphatic space | 9. Nucleus |
| 5. Concentric lamellae | 10. Canaliculi |